



No. 1

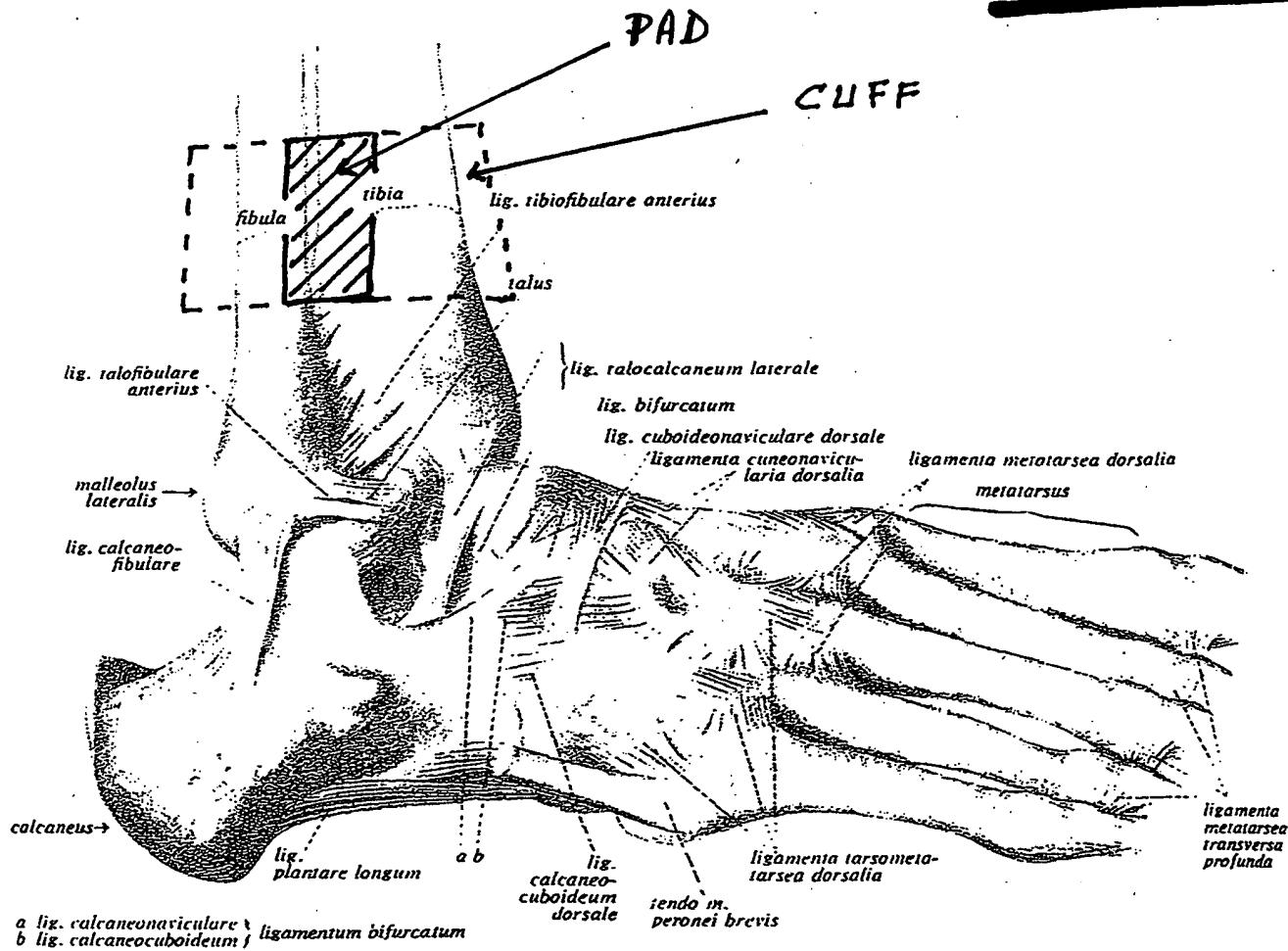

Fig. 246. Bänder des Fußes, ligamenta pedis, Ansicht von der dorsalen Fläche und von der lateralen Seite.

BEST

COPY

BEST AVAILABLE COPY



NOV 09 2005

237

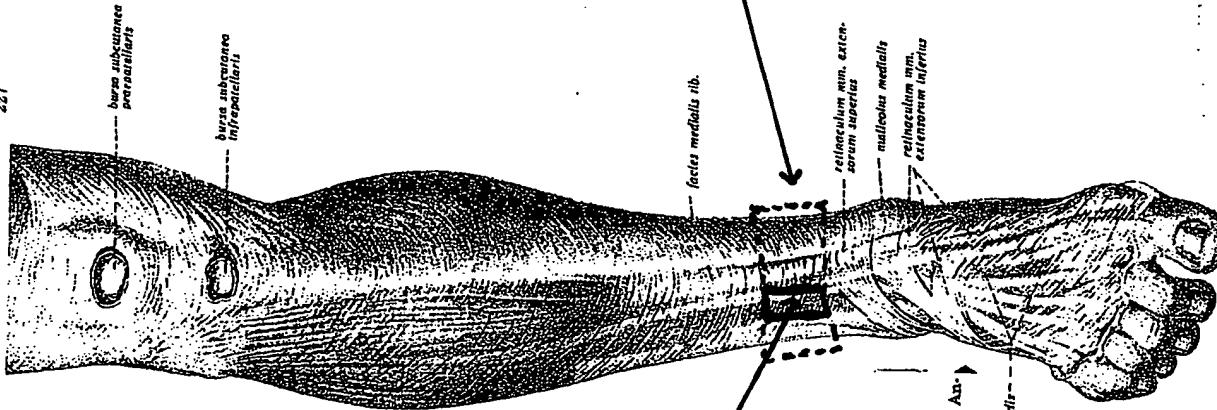

No. 2

卷之三

Copy

BEST AVAILABLE COPY



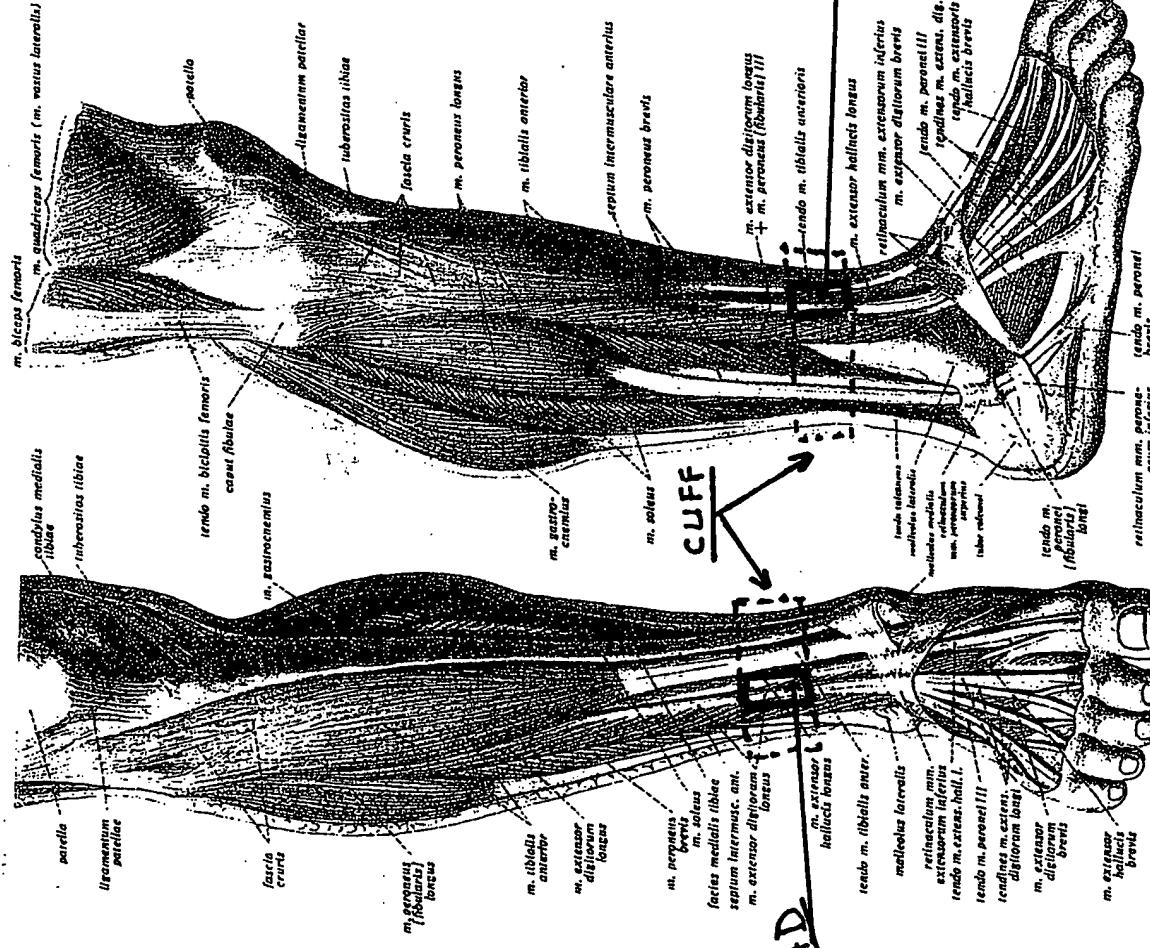

*retinaculum min. peroneum brevis*

Fig. 330. Fasie des Unterschenkels in der Ansicht von vorne und *fascia dorsalis media*.



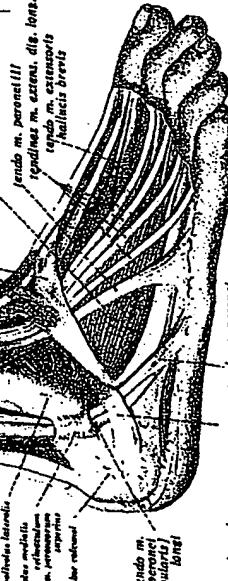

四二一